



ALLIANCE™

(<https://gsa.rakadev.com>).



**Responsible
Seafood**
ADVOCATE



Health &
Welfare

Common diseases of pangasius catfish farmed in Vietnam

1 July 2008

By Tu Thanh Dung , Nguyen Thi Nhu Ngoc , Nguyen Quoc Thinh , Dang Thuy Mai Thy , Nguyen Anh Tuan , Andrew Shinn and Margaret Crumlish

Bacterial infections and ectoparasites leading causes of mortalities



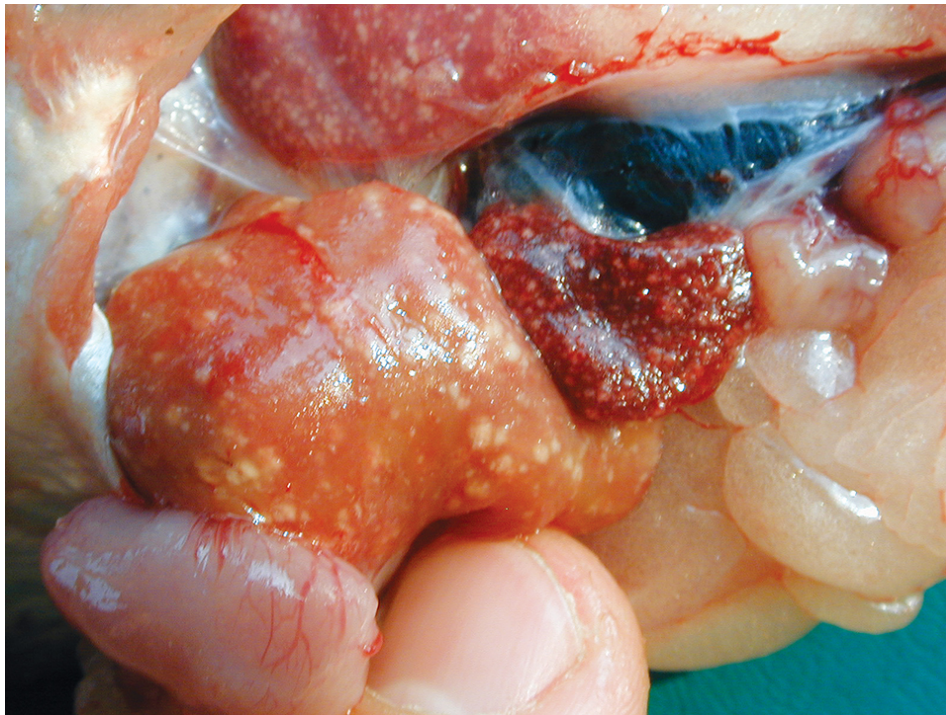

The clinical signs of *Edwardsiella ictaluri* infection in pangasius are numerous white spots on the kidney, spleen and liver.

The freshwater catfish (*Pangasius hypophthalmus*) is an indigenous fish species in high demand from global consumers. Commercial culture of pangasius in Vietnam provides improved socioeconomic status for thousands of Vietnamese producers.

As in other developing aquaculture ventures, health problems that include disease outbreaks from parasites and bacteria have been encountered. For pangasius, the most important disease problems are caused by the bacteria (*Edwardsiella ictaluri*), (*Aeromonas hydrophila*), (*A. sobria*) and (*A. caviae*).

Protozoan parasites encountered include organisms of the genera (*Microsporidium*), (*Myxobolus*), (*Henneguya*), (*Trypanosoma*), (*Ichthyonyctus*), (*Trichodina*), (*Balantidium*) and (*Epistylis*), as well as *Ichthyophthirius multifiliis*. Several metazoan parasites and noninfectious problems have also been reported.

Infectious diseases

Bacterial Conditions

Bacillary necrosis of pangasius. Bacillary necrosis of pangasius (BNP) is a serious and economically important bacterial infection caused by *E. ictaluri*. The disease occurs in all ages of fish, although high mortalities are reported in fingerlings and juvenile fish. Outbreaks decrease production and increase costs associated with treatment and high fish mortalities.

BNP shows few external signs at the beginning of the infection. Clinical signs are encountered immediately before death. Fish swim slowly at the surface of the water and when examined show pale color on skin and gills, and internal white spots on the liver, kidney and spleen.

The disease peaks during the rainy season, when temperatures drop below 28 degrees-C. In general, crowding, mixing and adverse climate conditions are considered risk factors for the development and spread of BNP. Today, the disease is widespread in the Vietnamese Mekong Delta and is difficult to avoid.

Careless treatment has unfortunately resulted in antimicrobial resistance in *E. ictaluri* treated with oxytetracycline or sulfonamides. Further studies are needed to establish the status of antimicrobial resistance and the transfer of genetically mobile antibiotic-resistant genes in pangasius-farming environments. To control the disease, further research on its pathogenesis and epidemiology, and the development of vaccines against *E. ictaluri* are needed.

Red spot disease. In fish affected with red spot disease, a group of motile *Aeromonas* species – *Aeromonas hydrophila*, *A. sobria* and *A. caviae*– causes general septicemia. The gross clinical signs associated with the condition are the presence of hemorrhages on the head, mouth and base of fins; a red, swollen vent; and pink to yellow ascitic fluid. Sometimes gas in the gut can be observed.

This infection often occurs at the change from dry to rainy season, especially during periods when fish are stressed during handling and transportation. Reducing stocking density and maintaining high-quality health management can significantly reduce the incidence of this bacterial problem in fingerlings and grow-out fish in ponds.



Aeromonas infections in *Pangasius* catfish cause petechial hemorrhages on the head, around the mouth and on the base of fins. Often the abdomen is enlarged with pink to yellow fluid.

Ectoparasites

Monogenea. The Monogenea group includes several gill and skin parasites that belong to (*Thaparocleidus*). They cause a seasonal incidence of symptoms, with heavy infections in both pond- and cage-cultured pangasius during the rainy season or periods of cooler weather.

The signs of disease include swimming slowly at the water surface, sloughing of mucus to try and remove the parasites and pale, swollen gills. Infected fish have a reduced appetite and as a consequence become weak and vulnerable to bacterial infections. Sporadic outbreaks can occur with low mortality. Treatment with formalin is effective.

Trichodina and *Epistylis* species, the most common parasites of pangasius catfish, cause heavy



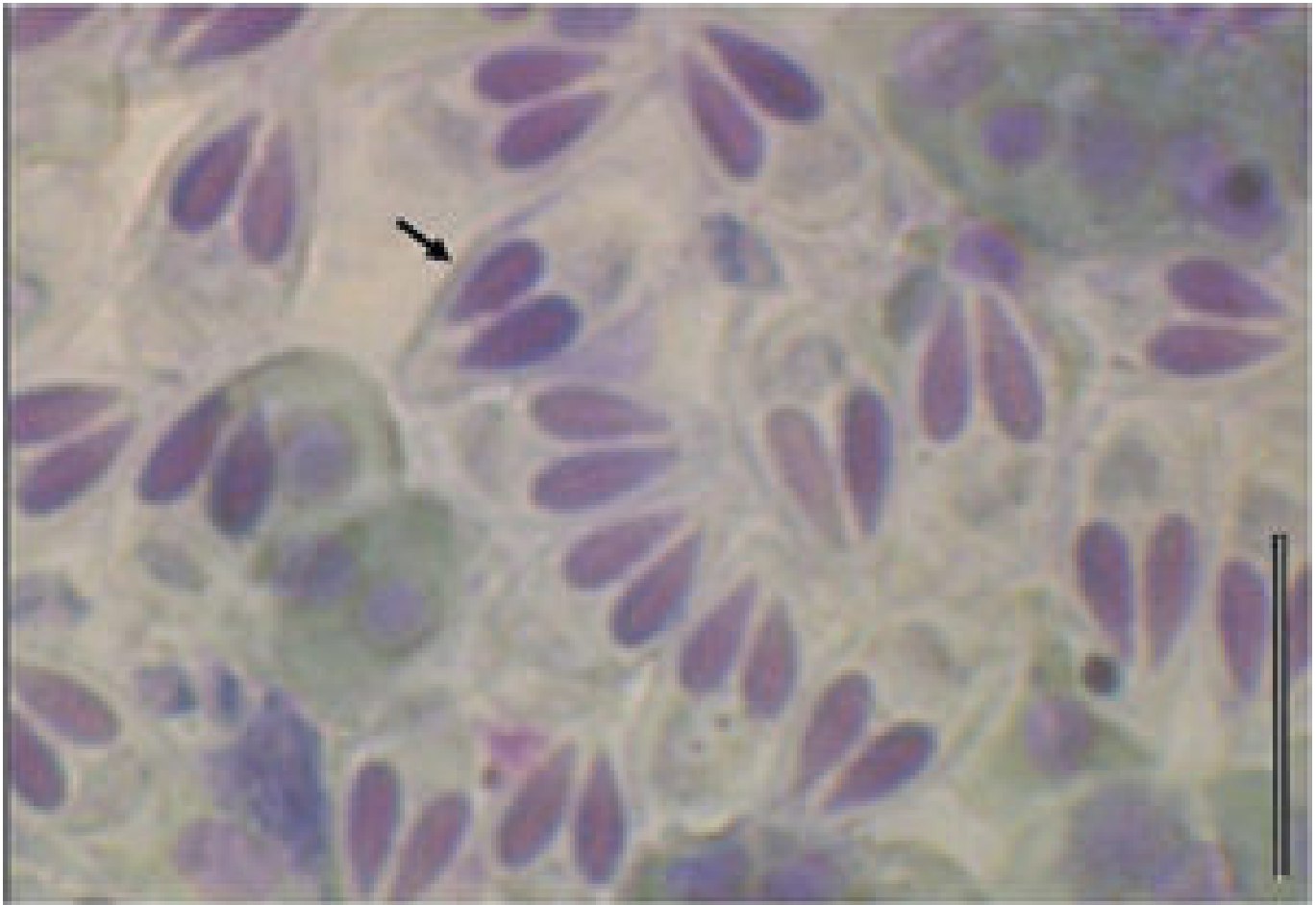

Myxobolus endoparasites can be observed on internal or external organs. Signs of their presence include white cysts containing spores (arrow) in the kidneys and gills.

infections responsible for mortalities during the nursing period. Infections can be observed year round but are heaviest when climate conditions are unstable, such as when downpours of rain are followed by periods of sunshine. The parasites are encountered most in ponds with high stocking densities and poor water quality.

The primary symptoms of infestation include breathing difficulties accompanied with anorexia, a dark coloration but with pale gills, fish swimming on the surface, flashing or movement through plants, and in serious cases, fin erosion. Copper sulphate or formalin can be used as a treatment. Generally, disinfection is an effective way to control the parasites.

White spot disease. White spot disease is caused by the ciliated protozoan *Ichthyophthirius multifiliis*. Fry swim slowly and mortalities are high within five to seven days when water temperatures are 25 to 28 degrees-C. Clinical signs are white spots less than 1 mm on the skin and gills. This ectoparasite is difficult to treat.

Endoparasites

Microsporidians. Microsporidians cause disease by obligate intracellular parasites. Occasionally, they infiltrate the muscles and viscera of cultured catfish. Although microsporidians are not regarded as important catfish parasites, the presence of certain species can significantly reduce the quality and appeal of fillets.

Myxobolus, Henneguya. (*Myxobolus*) species and (*Henneguya*) species belong to the Myxozoa and are commonly found on pangasius catfish. White cysts containing spores can be seen on internal or external organs with notable infections in the kidneys and gills. Infections are widespread, but there is no effective treatment. The disease can be controlled by drying and liming ponds to remove the intermediate oligochaete hosts.

Trypanosoma. The flagellate blood parasites of the *Trypanosoma* species are frequently found in farm-reared *P. hypophthalmus*. Flagellate infections do not produce any apparent pathological changes in the fish, and are therefore of questionable pathogenicity.

Balantidium, Ichthyonyctus. *Balantidium* and *Ichthyonyctus* species are ciliate protozoa found in the large and posterior intestines of juvenile and adult pangasius catfish. The pathogenesis of the organisms in pangasius is unknown. No therapy is applied.

A number of intestinal parasites have been found in or in close association with the guts of pangasius, including the nematodes and digeneans. However, further study is required to identify these more fully.

Signs of yellow fillet syndrome in *Pangasius* include discoloration of the fillet, pale light-yellow gills, yellow brown-green liver and a dark spleen. Yellow fluid is often encountered in the body cavity.

Noninfectious diseases

Red fillet syndrome. Red fillet syndrome affects adult catfish. It is usually defined by red spots in fillets, which consist of small petechial hemorrhages. Affected fish are unmarketable because they are regarded as poor quality by processors. The red spots disappear if the feed ration is reduced or stopped for at least one week and the water quality is improved, suggesting an environmental and/or feed related problem. No etiological agent was detected from histology samples.

Yellow fillet syndrome. Yellow fillet syndrome is typically observed in adult *P. hypophthalmus* during the flooding period. Although no single pathogen has been found in association with the pathology, the syndrome is commonly observed in association with other external parasites and these fish can become vulnerable to bacterial infection.

The gross clinical signs are anemia, weight loss, ascites and a yellowish discoloration of the fillets. Monitoring dissolved-oxygen levels several times a day and throughout the night is a routine practice in all ponds. The use of mechanical aeration with pump sprayers, large paddlewheels and diffused air systems – common during the flooding season in heavily stocked culture ponds – reduces the problem.

(Editor's Note: This article was originally published in the July/August 2008 print edition of the Global Aquaculture Advocate.)

Authors



TU THANH DUNG

College of Aquaculture and Fisheries
Cantho University
Cantho City, Vietnam

ttdung@ctu.edu.vn (<mailto:ttdung@ctu.edu.vn>).



NGUYEN THI NHU NGOC

College of Aquaculture and Fisheries
Cantho University
Cantho City, Vietnam

**NGUYEN QUOC THINH**

College of Aquaculture and Fisheries
Cantho University
Cantho City, Vietnam

**DANG THUY MAI THY**

College of Aquaculture and Fisheries
Cantho University
Cantho City, Vietnam

**NGUYEN ANH TUAN**

College of Aquaculture and Fisheries
Cantho University
Cantho City, Vietnam

**ANDREW SHINN**

Institute of Aquaculture
Stirling University
Stirling, Scotland, United Kingdom

**MARGARET CRUMLISH**

Institute of Aquaculture
Stirling University
Stirling, Scotland, United Kingdom

Copyright © 2023 Global Seafood Alliance

All rights reserved.